Supplementary Material

Effects of a Mixture of Acacia Honey and Povidone-Iodine on the Healing of Full Thickness Skin Wound in Normal and Dexamethasone Treated Rabbits





Muhammad Awais^{1,2}, Waqas Ahmad³, Akhtar Rasool Asif⁴, Sayyed Aun Muhammad¹, Iahtasham Khan^{1*}, Muhammad Amjad Ali⁵, Muhammad Qaiser Riaz¹ and Muhammad Saqib²

⁴Department of Animal Sciences, College of Veterinary and Animal Sciences, Jhang. ⁵Department of Clinical Sciences, Faculty of Veterinary Sciences, Bahauddin Zakariya University, Multan.

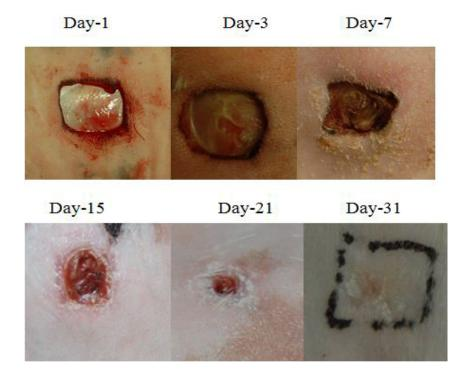

Supplementary Fig. 1. Effect of topical application of honey on different stages of wound healing in dexamethasone treated rabbits (experiment 2).

Copyright 2022 Zoological Society of Pakistan

¹Department of Clinical Sciences, College of Veterinary and Animal Sciences, Jhang.

²Department of Clinical Medicine and Surgery, Faculty of Veterinary Sciences, University of Agriculture, Faisalabad.

³Department of Clinical Sciences, KBCMA University College of Veterinary and Animal Sciences, Narowal.

^{*} Corresponding author: lahtasham.khan@uvas.edu.pk 0030-9923/2022/0001-0391 \$ 9.00/0

M. Awais et al.

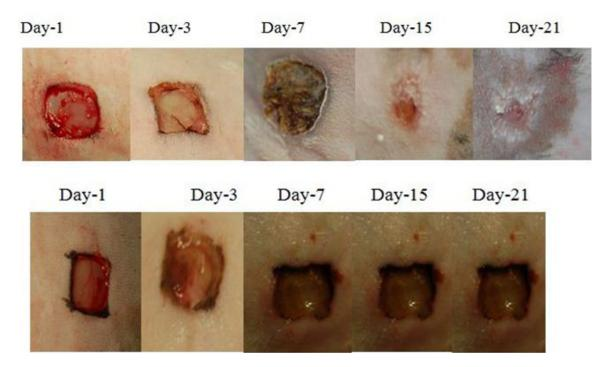

Supplementary Fig. 2. Effect of topical application of mixture of honey and povidone iodine (upper image set) and povidone iodine alone (lower image set) on different stages of wound healing in dexamethasone treated rabbits (experiment 2).

Effect of topical application of normal saline on different stages of wound healing in dexamethasone treated rabbits (experiment 2)

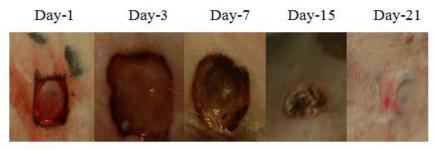

Effect of topical application of honey on different stages of wound healing in untreated rabbits (experiment 2)

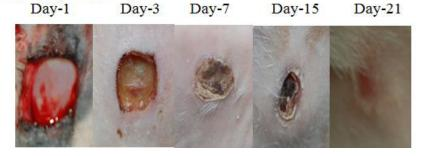

Supplementary Fig. 3. Effect of normal saline and honey on different stages of wound healing in dexathasone treated and untreated rabbits respectively.

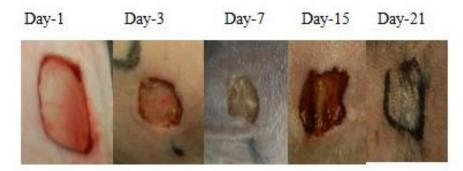

Effect of topical application of povidone iodine on different stages of wound healing in untreated rabbits (experiment 2)

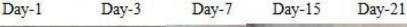

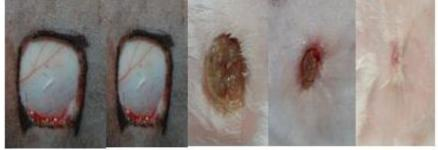

Effect of topical application of normal saline on different stages of wound healing in untreated rabbits (experiment 2)

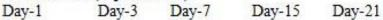

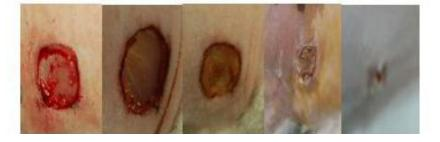

Supplementary Fig. 4. Effect of povidine iodine and normal saline on different stages of wound healing in untreated rabbits.



Supplementary Fig. 5. Different stages of measuring the tensile strength of healed tissue from untreated group of rabbits.